Tikrit University

College of Nursing

Basic Nursing Sciences



First Year - 2023-2024

Anatomy First stage

(عنوان المحاضرة)

Digestive system

by:

Asst. Lecturer:

Saif Mohammed Fanar

Digestive system:

Gastrointestinal tract (GIT):

Digestive system is a long tube extending from the mouth to the anus. It consist of:

- 1. Mouth.
- 2. Pharynx.
- 3. Esophagus.
- 4. Stomach.
- 5. Small intestine.
- 6. Large intestine.
- 7. Anus.

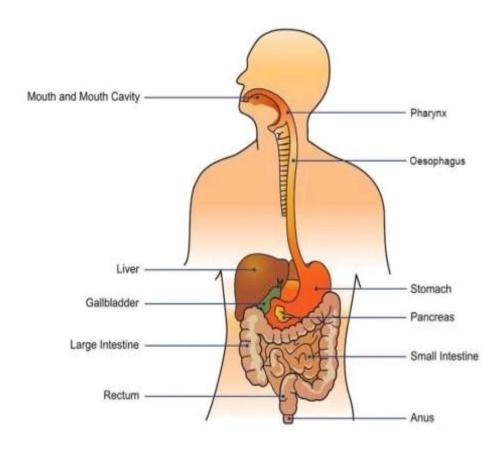

Digestion takes place in the alimentary canal and is aided by the accessory organs of digestion which is :

- 1. Salivary gland.
- 2. Liver.
- 3. Pancreas.

The abdomen can be divided into nine regions by imaginary line

- 1. Epigastrium.
- 2. Right hypochondrium.
- 3. Left hypochondrium.
- 4. Umbilical.
- 5. Left lumber.
- 6. Right lumber.
- 7. Hypogastrium.
- 8. Left iliac fossa.
- 9. Right iliac fossa.

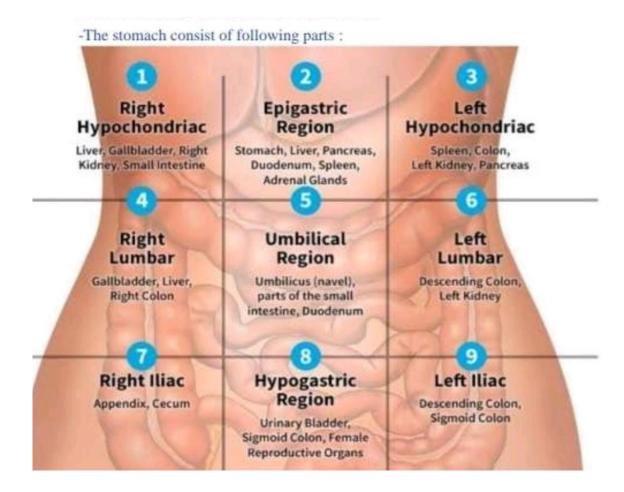

The mouth contain:

- 1. The ttongue.
- 2. Teeth.
- 3. Salivary glands: It's compose of locations
- Parotid gland.
- Sublingual gland.
- Submandibular gland.

Esophagus: is a muscular tube extending from the pharynx to the stomach it about (25) cm in length.

The stomach: is a dilated portion of alimentary canal. It is situated between the esophagus and the small intestine.

1. fundus.

- 2. body.
- 3. Antrium.
- 4. Pylorus.

Stomach Anatomy

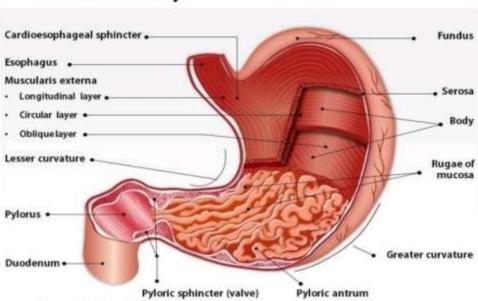

The small intestine:

Is a convoluted tube extending from the pylorus of the stomach to the large intestine. It is about 5 M long and consist of three parts:

- 1. Duodenum.
- 2. Jejunum.
- 3. Ileum.

Large intestine or colon:

It is about 1.5 M long extending from the end of ileum to the anus it consist of following parts:

- 1. Cecum and appendix.
- 2. Ascending colon.
- 3. Transverse colon.

- 4. Descending colon.
- 5. Pelvic or sigmoid colon.
- 6. Rectum.
- 7. Anus.



